

EUROPEAN JOURNAL OF
pd
PEDIATRIC DERMATOLOGY

Keratosis pilaris rubra faciei / Atopic dermatitis. 68

Localized cutaneous acrodermatitis and hyperimmunoglobulin E syndrome. 71

Periflexural eruptive lentiginosis. 75

Goltz syndrome (focal dermal hypoplasia). 79

Pityriasis rubra pilaris type IV. 83

Hyperimmunoglobulin E syndrome. 86

Incontinentia pigmenti. Recurrence of inflammatory lesions. 92

Hypomelanotic macules for suspecting tuberous sclerosis. 97

Deep plexiform neurofibroma and NF1. 113



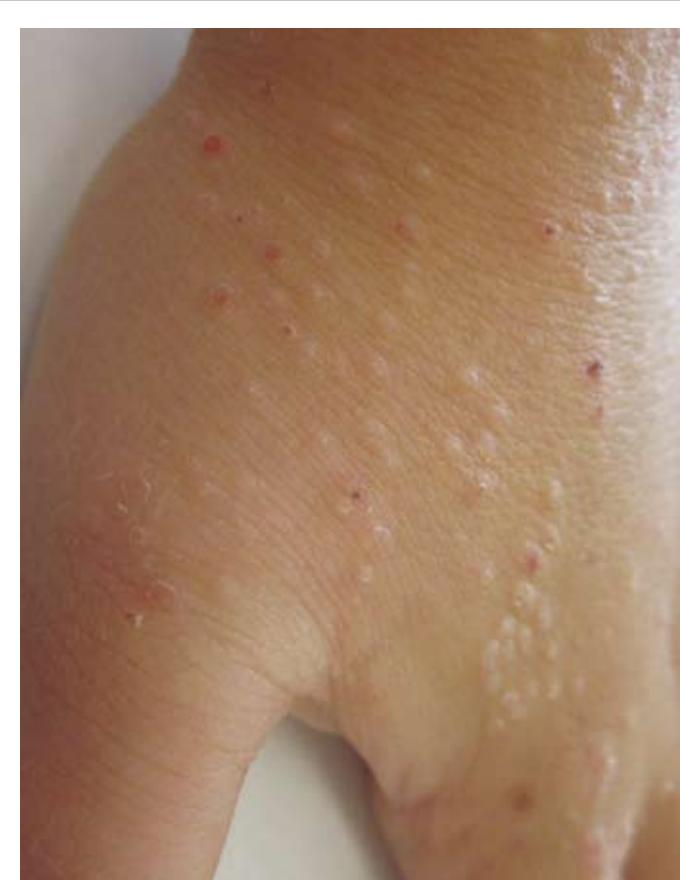

Monilethrix unveiled by initial androgenetic alopecia. 114

Connective tissue nevus with peripheral linear ramifications. 115

Reed nevus. 116

Herpes simplex in a child with Langerhans cell histiocytosis. 117

Familial molluscum contagiosum. 118

Tinea of the eyebrow region. 119

Acne of the violinist. 120

ICD with tincture of iodine. 121

Recurrent summer papular eruption. 122

GVHR and lichen sclerosus. 124

Lobulated pilomatricoma of the scalp. 125

POST-GRADUATE JOURNAL OF
THE EUROPEAN SOCIETY FOR
PEDIATRIC DERMATOLOGY
ISSN 1122 - 7672



vol. 21, 2 2011