

EUROPEAN JOURNAL OF

pd *on line*

PEDIATRIC DERMATOLOGY

Doppler ultrasound in the management of infantile hemangioma. 196

Biochemical markers in psoriasis 201

Ewing sarcoma of the distal phalanx of the great toe. 207

EBV-induced PLEVA-like eruption in a child with neuroblastoma. 213

Typical rash in systemic-onset juvenile idiopathic arthritis. 219

Childhood cellular neurothekeoma. 223

Multiple endocrine neoplasia syndrome. 226

Basidiobolomycosis in a girl. 230

Unilateral erythema



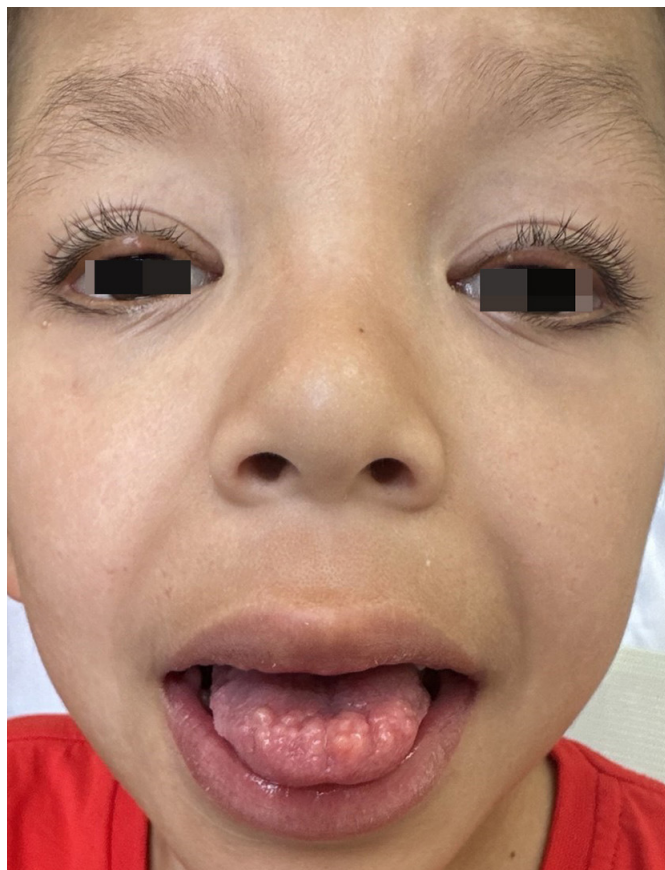

nodosum in a girl. 234

Plantar fibrolipomatous hamartoma in a patient with neurofibromatosis type 1. 238

Toxin-mediated perineal erythema in a 6-year-old boy. 241

Nipple hyperkeratosis in a girl. 243

Unilateral micronychchia associated with yellow nail. 246

Congenital onychodysplasia of the index finger in a newborn. 249

Occipital fibrous nodules leading to late diagnosis of tuberous sclerosis complex. 252

Efficacy of sirolimus in Klippel-Trenaunay syndrome. 255

POST-GRADUATE JOURNAL OF
THE EUROPEAN SOCIETY FOR
PEDIATRIC DERMATOLOGY
ISSN 2281 - 9649



European
Society for
Pediatric
Dermatology

vol. 35,

4

2025