

EUROPEAN JOURNAL OF

ped on line

PEDIATRIC DERMATOLOGY

Treatment of Spitz nevus and spitzoid lesions in children. 68

Transient abdominal telangiectasia of the newborn. 76

Urticaria multiforme in a 3-year-old child. 79

Capillary malformations. 85

Transient multiple neonatal onychodystrophy. Case report and review of the literature. 99

Acquired auricular cauliflower deformity in a child. 104

Erythrodermic sebopsoriasis in a 15-month-old child. 108



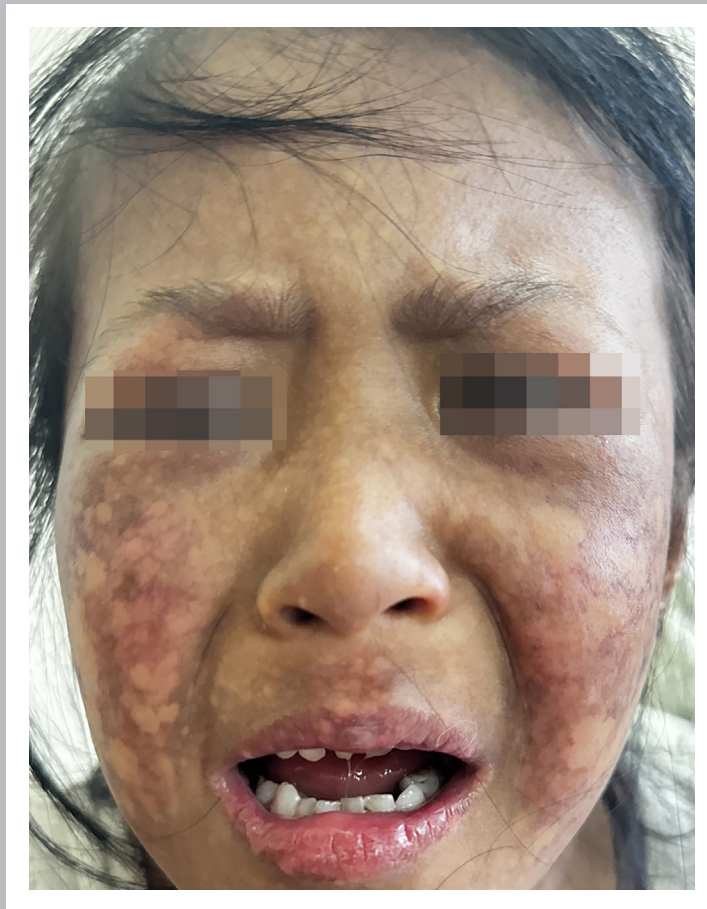

Rothmund-Thomson syndrome in a 6-year-old little girl. 112

Importance of skin lesions in diagnosing kwashiorkor. 116

Gorlin Goltz syndrome in childhood: report of two cases. 120

Perianal erosive papulonodular dermatosis secondary to surgery for Hirschsprung disease. 123

Genital ulcerated nodules revealing primary Epstein-Barr virus infection. 125

Cutaneous larva migrans in a 4-month-old child. 127

POST-GRADUATE JOURNAL OF
THE EUROPEAN SOCIETY FOR
PEDIATRIC DERMATOLOGY
ISSN 2281 - 9649



European
Society for
Pediatric
Dermatology

vol. 35,

2

2025